PUBLIC ARCHIVE NOTICE This document is published for historical, educational, and human rights documentation purposes. Personal identifiers have been redacted to protect privacy. The original unredacted document is retained by the author

John L. R. Rabson*, BSc MD, FRCPC

CARDIOLOGY CONSULTANT 1217 Medical Arts Building 233 Kennedy St., Winnipeg Manitoba, Canada [redacted for public archive]

ELECTROCARDIOGRAPH REPORT

Patient's Name:	Ms. B. [name redacted for public archive]
Date of Birth:	[redacted for public archive]
Referring Physician:	WILHELMUS P. GROBLER

DATE: December 7 2011

RHYTHM:	SINUS
RATE:	67
PR INTERVAL:	.14
QRS INTERVAL:	.08
QT INTERVAL:	.42
FRONTAL AXIS:	+30°

INTERPRETATION: THERE IS SOME ARTIFACT IN THE BASELINE THE T WAVE HOWEVER STILL APPEARS TO BE INVERTED IN LEADS V3, V4 AND V5.

BORDERLINE RECORD

1. MINOR NONSPECIFIC T WAVE CHANGE - POSSIBLY ARTIFACTUAL.

[Signature]

J.L. Rabson, MD, FRCPC

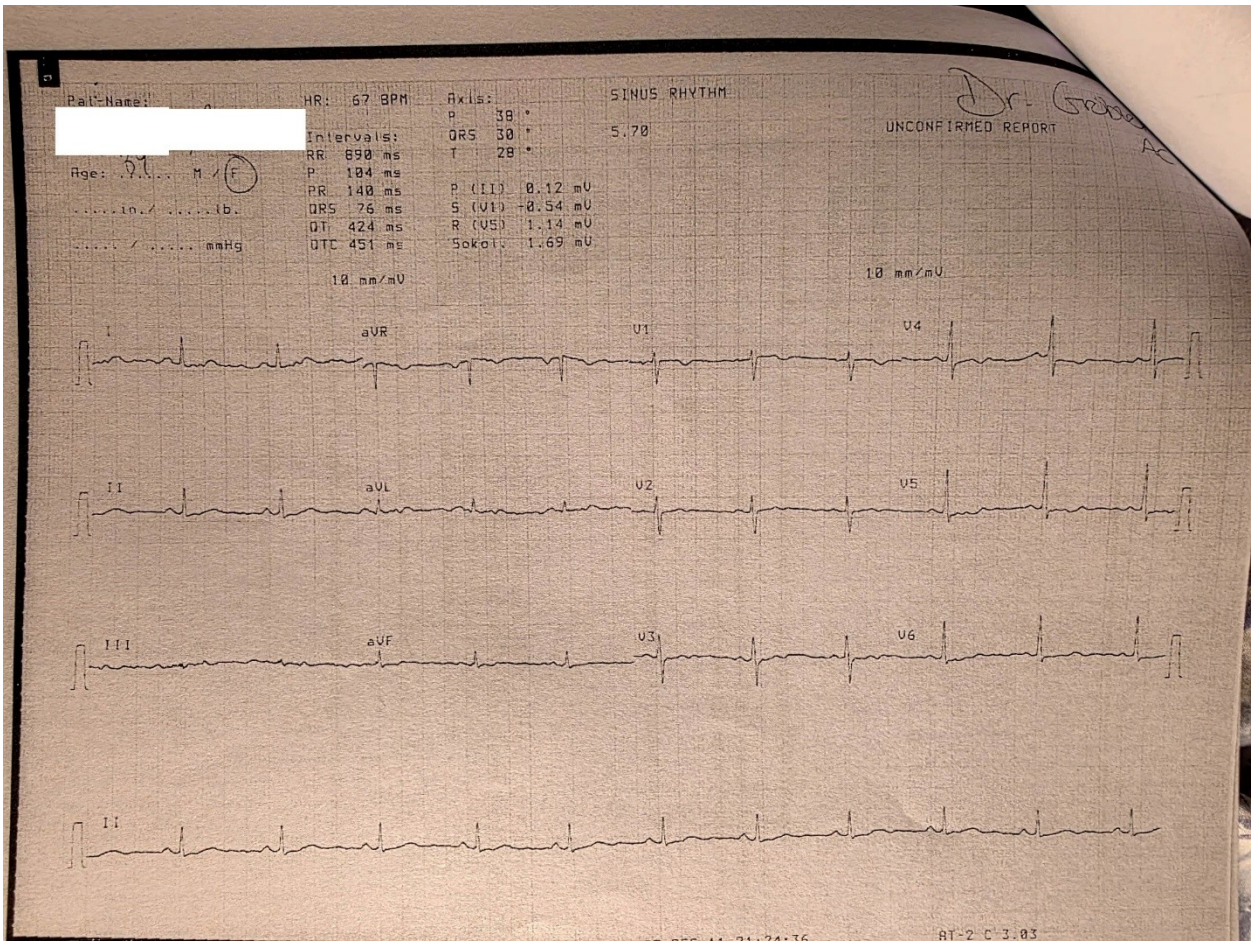
Pat-Name:
Age: ..... M / F
.....in./ .....lb.
..... / ..... mmHg
HR: 67 BPM
Intervals:
RR 890 ms
P 104 ms
PR 140 ms
QRS 76 ms
QT 424 ms
QTC 451 ms
Axis:
P 38 °
QRS 30 °
T 28 °
P (II) 0.12 mV
S (V1) -0.54 mV
R (V5) 1.14 mV
Sokol. 1.69 mV
SINUS RHYTHM
5.70
UNCONFIRMED REPORT
10 mm/mV
10 mm/mV
I
aVR
V1
V4
II
aVL
V2
V5
III
aVF
V3
V6
II
AT-2 C 3.03